Extra-Pelvic Endometriosis: A Systematic Review

Marina P Andres MD, Fernanda VL Arcoverde MD, Carolina CC Souza MD, Luiz Flavio C Fernandes MD, Mauricio Simões Abrão MD, PhD, Rosanne Marie Kho MD

PII: \$1553-4650(19)31256-7

DOI: https://doi.org/10.1016/j.jmig.2019.10.004

Reference: JMIG 3976

To appear in: The Journal of Minimally Invasive Gynecology

Received date: 25 August 2019
Revised date: 23 September 2019
Accepted date: 6 October 2019



Please cite this article as: Marina P Andres MD, Fernanda VL Arcoverde MD, Carolina CC Souza MD, Luiz Flavio C Fernandes MD, Mauricio Simões Abrão MD, PhD, Rosanne Marie Kho MD, Extra-Pelvic Endometriosis: A Systematic Review, *The Journal of Minimally Invasive Gynecology* (2019), doi: https://doi.org/10.1016/j.jmig.2019.10.004

This is a PDF file of an article that has undergone enhancements after acceptance, such as the addition of a cover page and metadata, and formatting for readability, but it is not yet the definitive version of record. This version will undergo additional copyediting, typesetting and review before it is published in its final form, but we are providing this version to give early visibility of the article. Please note that, during the production process, errors may be discovered which could affect the content, and all legal disclaimers that apply to the journal pertain.

© 2019 Published by Elsevier Inc. on behalf of AAGL.

### **Extra-Pelvic Endometriosis: A Systematic Review**

Marina P Andres, MD<sup>1,2\*</sup>; Fernanda V L Arcoverde, MD<sup>1\*</sup>; Carolina C C Souza, MD<sup>2</sup>; Luiz Flavio C Fernandes, MD<sup>1,2</sup>; Mauricio Simões Abrão, MD, PhD<sup>1,2</sup>; Rosanne Marie Kho, MD<sup>3</sup>

<sup>1</sup>Endometriosis Section, Gynecologic Division. Hospital das Clinicas HCFMUSP, Faculdade de Medicina, Universidade de Sao Paulo, Sao Paulo, SP, BR.

<sup>2</sup> Gynecologic Division, BP - A Beneficencia Portuguesa de Sao Paulo, Sao Paulo, SP, BR.

Benign Gynecology Surgery Section, Women's Health Institute, Cleveland Clinic.
Cleveland, OH, USA.
Downloaded for Anonymous User (n/a) at Dokuz Eylül University For personal use only. No other uses without permission.

Corresponding author:

Mauricio Simões Abrão, MD.

Rua São Sebastião 550, São Paulo, SP, Brazil. 04708-001. msabrao@mac.com

Phone: +55 01131503344

The authors declare no source of funding for this research study.

This paper has not been published elsewhere.

\*Co-first authors

### **Abstract**

Objective: To conduct a systematic review of the literature for patients with extra-pelvic deep endometriosis.

Data source: A thorough search was performed through PubMed/MEDLINE, EMBASE and Cochrane databases.

Methods of study selection: Following PRISMA guidelines, in the last 20 years that reported on primary extra-pelvic endometriosis were included (PROSPERO registration number CRD42019125370).

Tabulation and integration: Initial search identified 5.465 studies and 179 studies, mostly case reports and series, were included. A total of 230 parietal (PE), 43 visceral (VE), 628 thoracic (TE), 6 central nerve system (CNS), 12 extra-pelvic muscle or nerves pand onely. No other uses without permission. nasal endometriosis papers were identified.

Results: Abdominal endometriosis was divided into PE and VE. PE lesions involved primary lesions of the abdominal wall, groin and perineum where presenting symptoms were palpable mass (99%), cyclic pain (71%) and cyclic bleeding (48%). Pre-operative clinical suspicion was low and use of tissue diagnosis was indeterminate (25%), and a few (8%) malignancy suspected. Surgical treatment for PE included wide local excision (97%) with 5% recurrence and no complications. Patients with VE involving the abdominal organs – kidneys, liver, pancreas, biliary tract - were treated surgically (86%) with both conservative (51%) and radical resection (49%), with 15% recurrence and 2 major complications reported. In patients with TE involving the diaphragm, pleura and lung, isolated and concomitant lesions occurred and favored the right side (80%). Patients with TE presented with triad of catamenial pain, pneumothorax and hemoptysis. Thoracoscopic with resection followed by pleurodesis were the most

common procedures performed with 29% recurrence. Adjuvant medical therapy with GnRH was used in 15% of cases. Preoperative imaging with MRI was used in all cases of non-thoracic and non-abdominal endometriosis. Common symptoms were paresthesia and cyclic pain with radiation. Surgical resection was reported in 84% with improvement of symptoms.

Conclusions: Extra-pelvic endometriosis, traditionally thought to be rare, have been reported in a considerable number of cases. Heightened awareness and clinical suspicion of the disease, and multi-disciplinary approach is recommended to achieve prompt diagnosis and optimize patient outcomes. At this time, there are no comparative studies to provide recommendations regarding optimal diagnostic methods, treatment options and outcomes for endometriosis involving extra-pelvic sites.

Downloaded for Anonymous User (n/a) at Dokuz Eylül University For personal use only. No other uses without permission.

Keywords: Extra-pelvic endometriosis, parietal endometriosis, thoracic endometriosis, visceral endometriosis, lung endometriosis, nerve endometriosis, deep endometriosis

#### Introduction

Endometriosis, defined as the presence of endometrial glands and stroma outside the uterine cavity, is a chronic inflammatory condition that causes pain and infertility in 10-15% of reproductive age women. (1). Deep endometriosis is differentiated from peritoneal (or superficial) and ovarian endometriosis types by the presence of endometriotic nodules larger than 5 mm (2). The most commonly accepted theory for the pathogenesis of endometriosis is retrograde menstruation where endometrial cells reach the abdomino-pelvic cavity via the fallopian tubes during menses, and depending on local and host immunologic factors, the ectopic endometrial cells go through neoangiogenesis, survive and implant (3). This theory is supported by the finding that the most frequently encountered sites of endometrial implants are located within the dependent aspects of the pelvis, such as the pouch of Douglas, retrocervix and the colly. No other uses without permission. ligaments, rectosigmoid, and bladder (4).

Deep endometriosis has been found in extra-pelvic sites, such as the upper abdominal visceral organs, abdominal wall, diaphragm and pleura, perhaps as a result of peritoneal dissemination of endometrial implants and metaplasia (5). It also has been reported in even more distant sites, such as the central nervous system (brain, vertebral nervos) and the peripheral nervous system, perhaps by lymphatic or hematologic spread (6).

When extensive deep endometriosis involving distant sites and/or critical organs are encountered, the diagnosis and management of non-pelvic endometriosis can be extremely challenging and may result in delay in treatment. The main objective of this paper is to systematically review the literature to evaluate the clinical presentation, diagnostic methods, treatment modalities and outcomes of patients with extra-pelvic deep endometriosis.

#### **Methods**

### Search strategy

A systematic review following PRISMA guidelines was performed (7). The review was registered in PROSPERO international prospective registry of systematic reviews in February 2019 (number CRD42019125370).

A literature search was performed using PubMed/Medline, Embase and Cochrane databases on February 12<sup>th</sup>, 2019. A combination of the following terms and its synonyms were utilized: extra-pelvic endometriosis, abdominal wall, diaphragm, pancreas, lung, pleura, blood vessels, groin, liver, central nervous system, nasolacrimal, lumbar spine, skeletal muscle, pericardium, kidney, cicatrix, scar, skin, endometriosis, endometrioma. The complete search strategy is illustrated in Figure 1.

Downloaded for Anonymous User (n/a) at Dokuz Eylül University For personal use only. No other uses without permission.

#### Selection Criteria

Studies published in English, Spanish, Portuguese, French or Italian, in the last 20 years that reported on extra-pelvic endometriosis were included. To categorize the possible sites affected, studies were divided into the following: abdominal, thoracic and other (non-abdominal and non-thoracic) sites. Inclusion and exclusion criteria for each category are described in further detail below. Histological confirmation was required for inclusion of all cases, with exception of brain and heart endometriosis. Review articles and cancer-associated endometriosis studies were excluded. Definitions and specific selection criteria for each endometriosis category are provided below.

### Abdominal endometriosis

Abdominal endometriosis is divided into two types, parietal endometriosis (PE) and visceral endometriosis (VE), for clarification in this systematic review. Parietal endometriosis include primary lesions that involve the abdominal wall, groin and

perineum. Exclusion criteria for PE of the abdomen include previous abdominal surgery and for PE of the perineum, vaginal deliveries with episiotomy/ laceration and/or vaginal surgeries. All reports (including single case reports) were included. Endometriosis lesions found in abdominal organs, such as the liver, pancreas, kidney and gallbladder are grouped under visceral endometriosis (VE). All studies on bowel endometriosis were also excluded as these are categorized as pelvic endometriosis.

#### Thoracic endometriosis

Thoracic endometriosis (TE) are endometriosis lesions that involve the diaphragm, pleura and lung (8). Thoracic endometriosis involving these three sites are grouped together because patients usually present with the same symptoms of catamenial pain or pneumothorax and hemoptysis (9). Due to the large of large of the large of th

### Other sites of endometriosis

All reports (including single case reports) of endometriosis involving vascular, lymphatic and the central nervous system, skeletal muscles, and peripheral nerves were included. Since brain endometriosis is extremely rare and obtaining brain biopsies carries significant risks, histological confirmation was not required for this particular site of endometriosis.

### Study selection

Two reviewers (FVLA and CC) independently searched the literature. Conflicts regarding studies for inclusion were settled after discussion with a third author (MPA). Institutions, journals or authors were not concealed from the reviewers of this study.

#### Data extraction

Data was abstracted into tables independently by three reviewers (FVLA, CC,

LFCF and MPA), that included information on title, author's names, year of publication,
type of publication, patients age, site of endometriosis, symptoms, surgical antecedents,
coexistence of pelvic endometriosis, time to diagnosis, lesion size, imaging modality
used for the diagnosis, treatment, and outcomes after treatment. Recurrence was

defined by the original papers as recurrence of symptoms an/or recurrence of lesions by

imaging.

Downloaded for Anonymous User (n/a) at Dokuz Eylül University
For personal use only. No other uses without permission.

### Risk of bias and Statistical Analysis

Quality assessment was performed for all studies with more than ten patients by two reviewers (MPA and LFCF). Study Quality Assessment Tool was utilized according to the study design to assess the quality of observational studies (case series and casecontrol studies) (https://www.nhlbi.nih.gov/health-topics/study-quality-assessment-tools), while Quality the Assessment Tool for Diagnostic Accuracy (https://www.bristol.ac.uk/population-health-sciences/projects/quadas) was utilized for diagnostic accuracy studies. These questionnaires are composed by 9-14 questions regarding methodological quality of each included study. Based on such tools, authors critically appraised the included studies considering the risk for potential bias involving allocation, outcome measurement and confounding factors. Included studies were rated as "good" and "fair" quality, when there was a low risk of bias, and as "poor quality" when

there was a high risk of bias. Conflicts regarding study quality were resolved with the senior authors (RMK and MSA).

Data was abstracted from included studies and pooled as mean and standard deviation, median, absolute and relative frequencies.

### **Results**

Study Selection

The initial search identified 5,465 studies, of which 1,092 from Medline, 4,333 from Embase and 40 from Cochrane database. After the review of the titles and abstracts, a total of 179 studies, were included for this systematic review (see Flow Diagram Figure 2). Except for one case-control studies that evaluated for accuracy of MRI for diaphragmatic endometriosis and two other case control studies of the personal use only. No other uses without permission. endometriosis, all other studies that fulfilled the selection criteria were case reports and series.

For abdominal endometriosis, a total of 126 studies were included, of which 88 (10-95) PE and 38 (96-133) VE. Among PE papers, 86 were single case reports and small case series (< 10 patients), and two were large case series (>10 patients). Among VE papers, 38 were single case reports and small case series. A total of 34 total studies (134-167) of thoracic endometriosis were included and involved patients with lesions involving diaphragm, pleura and/or lung, of which 31 were case series/case reports and 3 were case-control studies. Five studies that reported on pericardial endometriosis were excluded for not having complete clinical information or were submitted as surgical video papers.

For other (non-abdominal, non-thoracic) rare endometriosis sites, 19 studies (168-185) total were identified, all of which were single case reports.

### Quality assessment

Data regarding study quality is provided in Table 1. A total of 149 studies were single case reports and 15 were small case series. It should be noted that single case reports or small case series carry a major risk for bias including that of over-interpretation, inability to determine cause-effect, and lack of ability to make generalizations due to the small sample size.

The remaining 15 studies of larger case series and case control studies included were assessed according to the tools previously described. Of case series studies, 60% (9/15) were rated as good, 20% (3/15) were rated as fair and 20% (3/15) as poor quality (Table 1). The main risk of bias in these studies were inadequate length of follow up (32, 36, 136, 147) and no description of statistical analysis utilized (32, 36, 136, 138, 140, 142-145, 147). Both case-control studies (135, 186) had no sample size calculation who other uses without permission. blinded evaluators, and no adjustment of confounding variables. The one study assessing diagnostic accuracy (141) was considered of good quality. Minor limitations of this study included the indeterminate period of time between the standard and index test required to be reasonably sure that the target condition did not change, and the lack of blinded evaluators.

### Abdominal Endometriosis

Findings for abdominal endometriosis are reported below according to two categories, parietal endometriosis (PE) and visceral endometriosis (VE).

#### Parietal Endometriosis

A total of 88 studies that included 230 patients with primary PE were included in this systematic review. Of the 230 patients with PE, 133 were in the groin, 82 were umbilical, thirteen were in the abdominal wall, and two in the perineum. All cases were

primary lesions, that is, patients did not have any previous abdominal and perineal surgery or vaginal deliveries. Associated pelvic endometriosis was evaluated in a total of 134 patients with PE and was found in 18% (25/134) of them. In these cases with associated pelvic endometriosis, the PE lesions were not contiguous to the associated lesions found in the pelvis.

Median age of patients with PE at presentation was 38.5 (25-73) years. The most common clinical presentations were palpable mass (99%, 221/223), cyclic parietal pain (71%, 76/107), umbilical bleeding (48%, 38/78), and acyclic parietal pain (32%, 32/110).

Imaging modality was reported by 86 studies that involved a total of 120 patients. Of these studies, ultrasound was the most common (41%; 50/120) imaging modality utilized to diagnose PE, followed by magnetic resonance imaging (MRI) (18%; 22/120) and computed tomography (CT) scan (12%;15/120) (Table 2). Of these, 37/26/145/1420 of these, 37/26/1420 of these, patients (36 umbilical, 4 inguinal, 4 abdominal wall and 1 perineal endometriosis) were submitted directly to biopsy or excision without previous imaging exam, relying on clinical findings only. Two large case series with 110 total patients on inguinal endometriosis did not provide information on imaging exams used for diagnosis. Twelve cases of percutaneous fine needle aspiration (FNA) of the parietal lesions were reported of which 66.7% (8/12) confirmed endometriosis, 25% (3/12) were inconclusive and in 8.3% (1/12) malignancy was suspected. In thirty cases, tissue biopsies were performed preoperatively, mostly on cutaneous lesions, while one core biopsy was performed for an abdominal wall lesion, all of which confirmed diagnosis of primary PE. Only 39% (85/214) of patients had a preoperative diagnosis of endometriosis. The main initial diagnoses were groin/abdominal wall hernia (42%; n=90), unknown mass (5%; n=11), granuloma (1.4%; n=3), and melanoma (1.4%; n=3).

Only five case reports of umbilical endometriosis described the use of preoperative medical treatment, one with combined oral contraceptive (COC), two oral

progestogens, and two with gonadotropin releasing hormone agonists (GnRHa). Following medical treatment, improvement of symptoms was reported in 60% (3/5) of patients. In one case using oral progestogen, the lesion was reported to decrease in size and no surgical treatment was required.

Surgery was performed in 97% (222/227) of PE cases and was performed by general surgeons in 71.1% (158/222) of cases, gynecologists in 15.7% (35/222), dermatologists in 7.6% (17/222), and plastic surgeons in 3.1% (7/222). Procedures performed varied depending on the topography of the endometriosis lesion, but mostly involved wide local excision of the lesion (99%; 220/222). For umbilical lesions, omphalectomy and reconstruction of the umbilicus (36.9%; 32/222) was performed.

Laparoscopic excision of two inguinal and one abdominal wall (transversus m.) endometriosis was reported in 0.9% (3/222) cases. Complete excision of Periodic State (n/a) at Dokuz Eylül University For Personal use only. No other uses without permission. accomplished in 99.3% (150/151) cases and no studies reported on any post-surgical complications.

Only ten cases reported the use of adjuvant hormonal treatment after surgical excision of which five used combined contraceptive, three GnRHa and two with progestins. Recurrences of PE lesions were described in 5% (7/135) of cases.

#### Visceral Endometriosis (VE)

A total of 43 patients with VE were included in this review (28 liver, 10 kidney, 3 pancreas, and 2 biliary tract) as shown in Table 2 (96-133). Median age of patients with VE was 40.3 (25-73) years. The most common presenting symptoms were upper abdominal pain (77%; 21/27) and abdominal mass (11%; 11/27) in patients with liver endometriosis; flank pain (60%; 6/10), hematuria (20%; 2/10), and pyelonephritis (20%; 2/10) in patients with kidney endometriosis; epigastric pain (100%; 3/3) and acute pancreatitis (33%; 1/3) in patients with pancreatic endometriosis; and acute liver failure

(50%; 1/2) and upper abdominal pain (50%; 1/2) in patients with liver endometriosis. Of all patients with VE, nine patients were postmenopausal, all of whom were with liver endometriosis. Of the nine postmenopausal patients, hormonal replacement therapy (HRT) use was reported in four, no HRT use in one, and no HRT information was available in the other four. In 32 of VE patients, previous or current pelvic endometriosis was investigated, and was reported in 62% (20/32) of them.

The most commonly used imaging modality for patients with VE was CT scan (72%; 31/43). Imaging findings were varied, comprising of simple and complex cystic lesions, and heterogeneous masses with and without contrast enhancement. Three percutaneous FNA biopsies were performed – two in kidney lesions suggesting endometriosis, and one in a liver lesion with unspecific results. Five percutaneous tissue biopsies were performed in liver lesions of which 80% confirmed endorflettics is cancer 20% User (n/a) at Dokuz Eylül University biopsies were performed in liver lesions of which 80% confirmed endorflettics is confirmed use only. No other uses without permission, showed only necrotic tissue. Endometriosis was suspected based on clinical history and exams in 37% (11/29) of cases. Malignancy was suspected in 37% (11/29) of cases, and other (non-endometriosis) benign conditions were suspected in 24% (7/29) of cases.

Thirty-six studies with a total of 39 patients reported on hormonal treatment for VE. Hormonal treatment alone, that is, with no surgical treatment, with danazol (aromatase inhibitor) was reported in 7.6% (3/39) of VE cases. Two of these patients had liver endometriosis (lesion size ranged from 1-5 cm) and one kidney endometriosis. Although length of follow up was not reported, these patients had improvement of symptoms with danazol treatment. A case report of a patient with an 11 cm right lobe liver endometriosis showed no improvement of symptoms nor reduction of the size of lesion after the use of GnRHa for one year. This patient required subsequent surgery with hepatectomy.

Surgery was performed in 86% (37/43) of total cases. One asymptomatic 73 year old patient with liver endometriosis (that measured 7 cm) was followed conservatively,

without medications or surgery with no subsequent intervention required. Conservative surgery procedures for VE were performed in 51% (19/37) and included local resection (40%; 15/37), drainage (5.4%; 2/37) and partial nephrectomy (5.4%; 2/37), while a more radical procedure was performed in 49% (18/37), including partial hepatectomy (3.0%; 11/37) and complete nephrectomy (10.8%; 4/37; Table 2). Intraoperative frozen section was obtained in two cases that confirmed endometriosis of the liver and a conservative lesion resection alone was performed.

Post-surgical complications for patients with VE included one death caused by liver failure seven days after partial hepatectomy for a pre-operative suspicion of hepatocarcinoma in a 43 years old patient who presented acutely with dilated intrahepatic bile ducts; and one biliary leakage after hepatic cystectomy that resolved with conservative management. Of the 42 surgical cases, 38.0% (16/42) dictable have an at Dokuz Eylül University For personal use only. No other uses without permission. recurrences, 15% (3/42) reported recurrences and in 54.7% (23/42) cases, information on recurrence was not reported. All 3 reported recurrences were in patients with liver endometriosis.

### Thoracic endometriosis

Thoracic endometriosis (TE) was reported in 34 case series studies (134-167) that included a total of 628 patients (Table 3). Of these, 11 studies (495 patients) reported on diaphragmatic endometriosis, 5 studies (90 patients) on pleural, and 21 studies (28 patients) on lung endometriosis. In 1,11% (7/628) patients, concomitant diaphragmatic, pleural and lung involvement was observed, while an isolated lesion on the diaphragm was noted in 44.5% (280/628) of patients, on the pleura in 12.7% (80/628) and in 4.5% (28/628) patients on the lung. Overall, the median age at presentation for patients TE was 22.6 (16-54) years. In all patients, diagnosis was confirmed with histology preoperatively by the presence of endometrial glands or stroma

or immunohistochemistry with positive nuclear staining for either estrogen or progesterone receptors. In six included studies (n=318), smoking history was evaluated because of the respiratory symptoms reported upon clinical presentation. There was no history of tobacco use in 73.8% (235/318) of patients with TE. Smoking regularly was reported in 14% (40/318) of patients.

Pneumothorax was the most common presenting symptom (69.9%; 439/628) in TE cases. TE was right sided in 80% of cases. The mean number of episodes of pneumothorax was  $3.1 \pm 2.7$ . The association of TE and pelvic endometriosis was found in 52.9% (186/351) women from 13 studies and the diagnosis of pelvic endometriosis was made through characteristic findings from imaging or pelvic surgery.

The most common initial imaging exam used was chest x-ray (31%; 189/600) to evaluate patients who present with pneumothorax episodes. Chest CT was redeffer mercian user (n/a) at Dokuz Eylül University For personal use only. No other uses without permission.

14.3% (90/628) of cases. There were no studies evaluating the accuracy of imaging methods for the evaluation of overall TE lesions.

Diaphragmatic and pleural endometriosis

Diaphragmatic endometriosis was reported in 11 identified studies with a total of 495 patients (Table 3). In these patients, catamenial pneumothorax was the most frequent symptom reported (41%; 202/495), followed by non-catamenial pneumothorax (25%; 123/495) and catamenial chest pain (10%; 49/495) with scapular or cervical radiation due to the phrenic nerve involvement.

One study with 33 patients with diaphragmatic endometriosis evaluated the accuracy of MRI for these lesions. This study reported a sensitivity of 83% for MRI, when using a fat-suppressed T1-weighted sequences for the diagnosis of diaphragmatic endometriosis.

Five studies reported on a total of 90 patients with pleural involvement. Main symptoms in patients with pleural endometriosis were catamenial pneumothorax in 61% (55/90), catamenial chest pain 23% (20/90) and hemoptysis in 1% (1/90).

The surgical approach of choice for the treatment of diaphragm and/or pleural endometriosis was video-assisted thoracoscopic surgery (VATS) in 12 of 13 studies (72%, 443/615). The main surgical VATS finding was a diaphragmatic defect, often with visualization of the liver through the defect.

Three studies reported the need for a thoracotomy for patients who have had a previous thoracotomy or with complex diaphragmatic lesions (that is, when the diaphragmatic lesions were proximal to the phrenic nerve or its main branches, or when their number, size and / or location prohibited an endoscopic resection) (144). In these studies, thoracotomy, as opposed to an endoscopic approached was preferred in product Eyrill University to avoid important adjacent structures, such as the phrenic nerve, superior vena cava or pericardium. In eight studies (n=151) pleural lesions were resected by pleurectomy or partial resection of lung parenchyma, followed by pleurodesis in all cases.

Surgical treatment of diaphragmatic lesions, reported in 370 patients, included coagulation of superficial endometriotic implants (27.2%; 101/370), and partial diaphragm resection and suturing (78.1%; 289/370) for deep lesions. Adjuvant hormonal therapy with GnRHa was prescribed routinely after surgical treatment in 15.5% (77/370) patients.

The follow up time for patients with pleural or diaphragmatic endometriosis ranged from 3 to 168 months in 10 studies (total of 478 patients). Recurrence of pneumothorax after surgical treatment was reported in 29.0% (139/478) cases of pleural/diaphragm endometriosis.

Lung endometriosis

Twenty-one studies reported on lung endometriosis with a total of 28 patients (Table 3). Median age of patients at presentation was 34.1(19-54) years. The main presenting symptom reported was catamenial hemoptysis (82.1%; 23/28), followed by cough (14.3%; 4/28), and pneumothorax (14.3%; 4/28). Dyspnea was reported by only 7.1% (2/28) of women with pulmonary endometriosis.

The most common initial exam performed for lung endometriosis was chest x-ray (39%; 11/28). Chest CT scan during menses was obtained and confirmed the presence and location of the parenchymal endometriotic lesion in 89% (25/28) of patients.

Lung endometriosis lesions were right sided in 62.5% (15/24), left sided in 29.0% (7/24) and bilateral in 8.3% (2/24) of cases. In 67% (19/28) of patients with lung endometriosis, bronchoscopy was performed and in only two patients, bronchial washing was performed and revealed endometrial cells.

Downloaded for Anonymous User personal use only

Downloaded for Anonymous User (n/a) at Dokuz Eylül University For personal use only. No other uses without permission.

Surgical treatment was performed in 82.1% (23/28) cases of pulmonary endometriosis. In 10.7% of cases, no surgery was performed and patients were referred for exclusive medical therapy with GnRHa. Most of the surgical procedures (59.0%; 13/22) were performed through video assisted thoracoscopy (VATS). They included pulmonary parenchymal resection associated with pleurodesis (73.9%; 17/23), lobectomy (21.7%; 5/23), and pleural resection (4.3%; 1/22). In 18.1% (4/22), information on surgical procedure was not provided. Additional pleural abnormalities such as red and brown pleural endometriotic lesions were ablated during surgery.

In three cases (10.7%; 3/28), patients were treated only with hormonal treatment with GnRHa. Three studies (involving three patients) did not provide any information regarding the use of preoperative nor adjuvant medical treatment. There were no recurrences after surgical or medical treatment during the median follow-up of 22.6 months (range: 4 to 60 months) in nine studies that involved 31 patients.

Other sites of extra-pelvic endometriosis

A total of 19 studies reported on 19 single cases of non-abdominal and non-thoracic sites of endometriosis (Table 4). These rare sites included six cases involving the central nervous system (one on brain, one on lumbar vertebra, and four on the conus medullaris), twelve patients with extra-pelvic muscles and peripheral nerves, and one case of nasal endometriosis. Patients age ranged from 21 to 58 years.

nerve (n=12) endometriosis, patients presented with pares hesia and cyclic pain with radiation according to the topographic site involvement. In 38.8% (7/18) cases, patients also presented with severe dysmenorrhea. In one case of brain endometriosis, symptoms of cyclic seizures, cyclic hemiparesthesia and cyclic headache were reported.

In endometriosis affecting the conus medullaris (n=4), patients also where seeing the characteristic of the conus medullaris (n=4), patients also where seeing the conus without permission.

In all cases of central nervous (n=6) and extra-pelvic muscles and peripheral

urinary retention and bowel dysfunction.

MRI was utilized in all cases of extra-pelvic endometriosis, which showed a hyperintense T1 or isointense T2 lesion. The mean size of these lesions were  $1.6 \pm 1.3$  cm (reported in in 2/6 cases) and  $4.5 \pm 3.1$  cm (reported in 10/12 cases), respectively.

In 83.3% (5/6) of central nerve endometriosis, surgical excision was the definitive treatment with complete resolution of symptoms. In four of these patients, complete resolution of symptoms was achieved and in one case of conus medullaris endometriosis who presented preoperatively with motor impairment of lower limbs and bladder and intestinal dysfunction, symptoms improved partially after surgery. The patient with brain endometriosis was treated exclusively with GnRHa and bilateral salpingo-ophorectomy with complete resolution of symptoms. Adjuvant hormonal treatment, with GnRHa (33.3%; 2/6) and danazol (66.6%; 4/6), was used in all cases of central nervous endometriosis.

Surgical excision was the definitive treatment in 91% (11/12) of muscular and peripheral nerve endometriosis cases, with complete and partial improvement of symptoms in 90.9% (10/11) and 9% (1/11), respectively. In one case of endometriosis affecting the gluteal muscle and nerve, the patient presented preoperatively with motor dysfunction that did not improve after surgery. Adjuvant hormonal therapy after muscular/ peripheral nerve endometriosis resection was reported in 33.3% (4/12) cases, with GnRHa in three cases and combined contraceptive in one case. One patient with extra-pelvic sciatic endometriosis was treated exclusively with GnRHa with complete resolution of symptoms. Follow up time reported in five cases was 6-72 months with no recurrences noted.

One study reported on a rare case of nasal endometriosis in a 35 year-old patient who presented with cyclic epistaxis. Nasal endoscopy with biophysical ferometriosis at Dokuz Eylül University endometriosis. Patient was treated with medical treatment (GnRHa) with complete resolution of symptoms after a follow up of 5 years.

#### **Discussion**

Primary extra-pelvic endometriosis can affect nearly every organ system of the female body (Figure 3). This systematic review revealed that extra-pelvic and distant disease, historically considered to be rare, have been reported by a considerable number of studies such that the incidence may not be that rare after all. The collection of data from the case reports and series provides cumulative insight but precludes us from making conclusive statements regarding incidence or cause-effect. This study is also limited by the lack of comparison analysis data available regarding diagnostic tools, medical and surgical treatment outcomes for these lesions. Aware of these limitations, we provide here a synthesis of the cumulative data obtained from the identified studies

in order to gain greater understanding of the different extra-pelvic sites of involvement, various clinical presentation, pre-operative diagnostic methods, treatment options and outcomes of patients with this challenging disease.

Sites of involvement. Because of its extra-pelvic location, clinical suspicion for endometriosis was reportedly low (39%) and most patients were treated by non-gynecologic providers (84%). Abdominal and thoracic endometriosis, specifically inguinal, umbilical and diaphragmatic endometriosis, accounted for most of the cases identified in this review. In the general surgery literature, 7.3% of female patients who underwent inguinal hernia surgery were noted to have inguinal endometriosis (36). The umbilicus, abdominal wall muscles, and the perineum also can be affected with primary PE. Compared to PE, fewer cases of VE were reported involving different abdominal organs- liver, kidney, and pancreas, and where a large proportion of the perineum also concomitant pelvic endometriosis was noted (62%). A thorough pelvic survey should therefore be performed when a patient with VE is encountered.

Thoracic endometriosis is reported to occur more frequently as an isolated diaphragm lesion, followed by pleural lesion and lung. In most cases of TE, lesions involving the diaphragm, pleura and lung coexist and reflect the multiple observed presentations of thoracic endometriosis syndrome (described below). A majority (80%) of TE was noted to favor the right side which may support the previously proposed theory that endometriosis travels from the peritoneal cavity to the chest via diaphragmatic defects, implanting in the pleural surface and adjacent lung (155, 187).

Malignancy represented the most common (37%; 11/29) differential diagnosis in many of the reported VE cases. Knowing that overtreatment for an erroneous diagnosis can be fatal (96), awareness of the various possible sites for endometriosis could heighten the clinical suspicion so that delay in diagnosis can be avoided and proper treatment hastily provided.

Clinical presentation. Patients with extra-pelvic endometriosis in the abdomen, thoracic and distant sites were predominantly of reproductive ages, specifically in the 30's-40's age range. Less frequently, cases of menopausal women were reported, primarily with visceral (nine patients with liver endometriosis) and extra-pelvic musclecutaneous involvement (one patient with dorsal skin endometriosis). Clinical presentation varied depending on the topographical site of involvement - mass, cyclic bleeding and pain for abdominal endometriosis; pneumothorax and chest pain for thoracic; cyclic muscle pain and neurological symptoms for patients with muscular and nerve involvement.

The diagnosis of TE is difficult and depends heavily on clinical suspicion (188).

Patients with suggestive symptoms or proven pelvic endometriosis with chest complaints should alert the gynecologist to possible thoracic involvement. Thoracic endometriosis of the gynecologist to possible thoracic involvement. Thoracic endometriosis of the gynecologist to possible thoracic involvement. Thoracic endometriosis of the gynecologist to possible thoracic involvement. Thoracic endometriosis of the gynecologist to possible thoracic involvement. Thoracic endometriosis of the gynecologist of possible thoracic involvement. Thoracic endometriosis of the gynecologist of the gynecologist of possible thoracic involvement. Thoracic endometriosis of the gynecologist of possible thoracic involvement. Thoracic endometriosis overlapping overlapping, or thoracic endometriosis with chest complaints of the gynecologist of gynecologist of gynecologist of the gynecologist of gyneco

Pre-operative imaging methods and tissue diagnosis. Ultrasound appears to be the more commonly used modality for superficial (cutaneous, abdominal) lesions while CT scans or MRI were utilized for intra-abdominal and difficult to access lesions. When patients with TE present with pneumothorax, chest x-ray was the most commonly used

imaging modality for evaluation followed by chest CT. Radiologic findings in patients with TE varied to reveal pneumothorax, pleural effusions, nodules, opacities and nodular infiltrates, thin-walled cavities, segmental atelectasis, or bullous formation (189). Based on one study, the use of MRI imaging for the diagnosis of endometriosis of the diaphragm has a sensitivity of 83%. MRI findings of diaphragmatic lesions can vary from punctate spots and plaques to deep nodules, better depicted on fat-supressed T1-weighted sequences (141). As there were no comparative studies identified that compared different imaging modalities, we are unable to determine which imaging tool is optimal for abdominal or thoracic endometriosis disease.

While the suspicion for endometriosis was made based primarily on clinical history and exam alone, in some cases, malignancy was suspected that may have led to a more aggressive surgical procedure. Percutaneous biopsies, FNA and frozen section section of the persual decomposition of the persual decomposit

Treatment options and outcomes. When endometriosis was confirmed with preoperative tissue diagnosis, observant management alone without medical or surgical treatment has been reported in asymptomatic patients. In most other cases, surgery was indicated to obtain and confirm the diagnosis. With the limited evidence, we are unable

to determine the best treatment choice for each type and extent of extra-pelvic endometriosis. For most cases, however, surgical treatment was performed and varied from ablation, partial or complete resection, or bilateral oophorectomies. Surgery with complete excision for superficial lesions of PE was performed in 97% of reported cases with no reported subsequent complications and low recurrence rates (5 and 15%) (99-101, 107, 109, 112, 115, 116, 125, 128, 129). In contrast to patients with PE, major complications (including biliary leak and death) and recurrences are reported in patients with VE (96, 126).

Treatment of TE is predominantly surgical, due to the high failure rate of isolated hormonal therapy. Conservative focal resections and repair of pleural and diaphragmatic defects through thoracoscopy, combined with or without laparoscopy, were the surgical principles advocated. Because recurrence of pleural/diaphragm endominating significantly at Dokuz Eylül University For personal use only. No other uses without permission. surgical resection was reported in up to a third of surgical cases, we recommend that adjuvant hormonal therapy and/or continued close surveillance of these patients should be considered.

In severe cases of extra-pelvic endometriosis where surgical resection was deemed to incur significant risks, the use of GnRH agonist with bilateral oophorectomies had been successful in achieving complete resolution of symptoms such as in extra-pelvic sciatic nerve, brain and intra-nasal endometriosis. For neural involvement, persistent long term motor/sensory impairment have been reported after surgical excision.

#### Conclusion

The large body of case reports and series identified in this systematic review reveals that extra-pelvic endometriosis may not be that rare after all. However, evidence-based approach to the diagnosis and treatment of affected patients remains enigmatic given its low prevalence and the limited quality of studies available in the literature. The

development of a worldwide registry of patients with extra-pelvic endometriosis from multiple high volume centers may overcome these limitations. Detailed reporting of cases with clearly defined data points and validated patient assessment tools would be helpful. For now, the prompt diagnosis and proper treatment of extra-pelvic endometriosis requires a heightened level of awareness of this disease entity. Also, as patients often present initially to non-gynecologic services, multi-disciplinary collaboration and approach is critical in order to optimize patient outcomes.

### References

Dunselman GA, Vermeulen N, Becker C, Calhaz-Jorge C, D'Hooghe T, De Bie B, et al. ESHRE guideline: management of women with endometriosis. Hum Reprod.
 Downloaded for Anonymous U For personal use only.

Downloaded for Anonymous User (n/a) at Dokuz Eylül University For personal use only. No other uses without permission.

- 2. Nisolle M, Donnez J. Peritoneal endometriosis, ovarian endometriosis, and adenomyotic nodules of the rectovaginal septum are three different entities. Fertil Steril. 1997;68(4):585-96.
- 3. Koninckx PR, Ussia A, Adamyan L, Wattiez A, Gomel V, Martin DC. Pathogenesis of endometriosis: the genetic/epigenetic theory. Fertil Steril. 2018.
- 4. Johnson NP, Hummelshoj L, Adamson GD, Keckstein J, Taylor HS, Abrao MS, et al. World Endometriosis Society consensus on the classification of endometriosis. Hum Reprod. 2017;32(2):315-24.
- 5. Matalliotakis M, Goulielmos GN, Kalogiannidis I, Koumantakis G, Matalliotakis I, Arici A. Extra pelvic endometriosis: Retrospective analysis on 200 cases in two different countries. Eur J Obstet Gynecol Reprod Biol. 2017;217:34-7.

- 6. Jerman LF, Hey-Cunningham AJ. The role of the lymphatic system in endometriosis: a comprehensive review of the literature. Biol Reprod. 2015;92(3):64.
- 7. Moher D, Liberati A, Tetzlaff J, Altman DG, Group P. Preferred reporting items for systematic reviews and meta-analyses: the PRISMA statement. BMJ. 2009;339:b2535.
- 8. Joseph J, Sahn SA. Thoracic endometriosis syndrome: new observations from an analysis of 110 cases. Am J Med. 1996;100(2):164-70.
- 9. Larraín D, Suárez F, Braun H, Chapochnick J, Diaz L, Rojas I. Thoracic and diaphragmatic endometriosis: Single-institution experience using novel, broadened diagnostic criteria. J Turk Ger Gynecol Assoc. 2018;19(3):116-21.

Downloaded for Anonymous User (n/a) at Dokuz Eylül University For personal use only. No other uses without permission.

- 10. Cinel ZL, Kösemetin D, Güler K, Tuncer EO. Spontaneous abdominal wall endometriosis diagnosed by fine needle aspiration. 2011;22:133.
- 11. Crespo R, Puig F, Marquina I. Pyramidalis muscle endometriosis in absence of previous surgery. Int J Gynaecol Obstet. 2005;89(2):148-9.
- 12. Esinler I, Guven S, Akyol D, Guvendag Guven ES, Taskiran C, Ayhan A. Abdominal wall endometriosis without previous surgery. J Obstet Gynaecol. 2004;24(8):931.
- 13. Fernandes R, Alves J, Puga M, Afors K, Wattiez A. Laparoscopicaly management of an abdominal wall endometrioma. ESGE 23rd annual congress. 2014;11:56-7.

- 14. Giannella L, La Marca A, Ternelli G, Menozzi G. Rectus abdominis muscle endometriosis: case report and review of the literature. J Obstet Gynaecol Res. 2010;36(4):902-6.
- 15. Ideyi SC, Schein M, Niazi M, Gerst PH. Spontaneous endometriosis of the abdominal wall. Dig Surg. 2003;20(3):246-8.
- 16. Kocakusak A, Arpinar E, Arikan S, Demirbag N, Tarlaci A, Kabaca C. Abdominal wall endometriosis: a diagnostic dilemma for surgeons. Med Princ Pract. 2005;14(6):434-7.
- 17. Mubarak SA, Huang KG, Adlan AS. Laparoscopic view of abdominal wall endometrioma. Gynecology and Minimally Invasive Therapy. 2016;5:33--4.

Downloaded for Anonymous User (n/a) at Dokuz Eylül University For personal use only. No other uses without permission.

- 18. Papavramidis TS, Sapalidis K, Michalopoulos N, Karayanopoulou G, Raptou G, Tzioufa V, et al. Spontaneous abdominal wall endometriosis: a case report. Acta Chir Belg. 2009;109(6):778-81.
- 19. Parra PA, Caro J, Torres G, Malagón FJ, Tomás F. [Primary endometriosis of the abdominal wall: an entity to be included in the differential diagnosis of abdominal wall masses]. Cir Esp. 2006;79(1):64-6.
- 20. Raddaoui E, Ameeri S. Abdominal wall endometriosis: a report of 2 cases with primary diagnosis by fine needle aspiration. Acta Cytol. 2010;54(2):214-6.
- 21. Sidiropoulou Z, Sousa AC, Gameiro P, Madureira R. Spontaneous abdominal wall endometriosis, a case report and a literature review. Journal of Clinical and Diagnostic Research. 2009;3:1931--4.

- 22. Na YJ, Kim HG, Song YJ, Jeon H, Yeom J. A case of inguinal endometriosis in the absence of previous gynecologic surgery. 2010;17:s135.
- 23. Borghans RA, Scheeren CI, Dunselman GA, Vliegen RF. Endometriosis of the groin: the additional value of magnetic resonance imaging (MRI). JBR-BTR. 2014;97(2):94-6.
- 24. Licheri S, Pisano G, Erdas E, Ledda S, Casu B, Cherchi MV, et al. Endometriosis of the round ligament: description of a clinical case and review of the literature. Hernia. 2005;9(3):294-7.
- 25. Boereboom CL, Watson NF, Sivakumar R, Atwal G, Tierney GM. Endometriosis presenting as an acute groin swelling: a case report. Cases J. 2009;2:6438.

Downloaded for Anonymous User (n/a) at Dokuz Eylül University
For personal use only. No other uses without permission.

nal hernia due to

- 26. Bruna M, Martín G, Dávila D, Rayón JM, Roig JV. False inguinal hernia due to endometriosis in the round ligament. Progresos de Obstetricia y Ginecologia. 2010;53:320-3.
- 27. Silberman EA, Quildrían SD, Vigovich FA, Porto EA. [Inguinal endometriosis of the round ligament]. Cir Esp. 2011;89(7):469-70.
- 28. Yu M, McKay G. Inguinal endometriosis. Diagnostic considerations & management. 2018;58:88.
- 29. Tokue H, Tsushima Y, Endo K. Magnetic resonance imaging findings of extrapelvic endometriosis of the round ligament. Jpn J Radiol. 2009;27(1):45-7.
- 30. Khetan N, Torkington J, Watkin A, Jamison MH, Humphreys WV. Endometriosis: presentation to general surgeons. Ann R Coll Surg Engl. 1999;81(4):255-9.

- 31. Wolfhagen N, Simons NE, de Jong KH, van Kesteren PJM, Simons MP. Inguinal endometriosis, a rare entity of which surgeons should be aware: clinical aspects and long-term follow-up of nine cases. Hernia. 2018;22(5):881-6.
- 32. Mourra N, Cortez A, Bennis M, Guettier C, Zaatari G, Duvillard P, et al. The groin: an unusual location of endometriosis-a multi-institutional clinicopathological study. J Clin Pathol. 2015;68(7):579-81.
- 33. Granese R, Cucinella G, Barresi V, Navarra G, Candiani M, Triolo O. Isolated endometriosis on the rectus abdominis muscle in women without a history of abdominal surgery: a rare and intriguing finding. J Minim Invasive Gynecol. 2009;16(6):798-801.
- 34. Wang CJ, Chao AS, Wang TH, Wu CT, Chao A, Lai CH. Challenge in the management of endometriosis in the canal of Nuck. Fertil Steril. 2009;91(3):936:e9-ik-lanly. No other uses without permission.
- 35. Bagul A, Jones S, Dundas S, Aly EH. Endometriosis in the canal of Nuck hydrocele: An unusual presentation. Int J Surg Case Rep. 2011;2(8):288-9.
- 36. Miyazaki K. Inguinal endometriosis: A retrospective study. Hernia. 2017;21(1):S99.
- 37. Ramsanahie A, Giri SK, Velusamy S, Nessim GT. Endometriosis in a scarless abdominal wall with underlying umbilical hernia. Ir J Med Sci. 2000;169(1):67.
- 38. Bordel Gómez MT, Román Curto C, Cardeñoso Alvarez E, Santos Durán JC, Sánchez Estella J, Corral de la Calle M. [Spontaneous cutaneous umbilical endometriosis]. Actas Dermosifiliogr. 2006;97(10):666-8.

- 39. Pérez-Cejudo JA, Piqué E, Arduan I, Palacios S, Sánchez C, Rodríguez M, et al. [Umbilical cutaneous endometriosis associated with a large uterine myoma]. Actas Dermosifiliogr. 2005;96(1):43-5.
- 40. Kourouma HS, Ecra EJ, Allou AS, Kouyaté M, Kouassi YI, Kaloga M, et al. [Umbilical endometriosis mimicking a keloid in a young black woman: A case report]. Ann Dermatol Venereol. 2017;144(10):617-20.
- 41. Rzepecki AK, Birnbaum MR, Cohen SR. A Case of Primary Umbilical Endometriosis. J Cutan Med Surg. 2018;22(3):325.
- 42. Iida A, Kobayashi K, Sugiyama S, Hirose K, Moriyama S. A case report of umbilical endometriosis treated with minimum laparoscopic surgery. 2017;43:133--4.

Downloaded for Anonymous User (n/a) at Dokuz Eylül University For personal use only. No other uses without permission.

- 43. Shah H, Diaz-Cano S, Pozo-Garcia L. An umbilical bleeding nodule. BMJ Case Rep. 2017;2017.
- 44. Kerr OA, Mowbray M, Tidman MJ. An umbilical nodule due to endometriosis. Acta Derm Venereol. 2006;86(3):277-8.
- 45. Pandey D, Sharma R, Salhan S. Catamenial Pain in Umbilical Hernia with Spontaneous Reduction: An Unusual Presentation of a Rare Entity. J Clin Diagn Res. 2015;9(8):QD09-11.
- 46. Paramythiotis D, Stavrou G, Panidis S, Panagiotou D, Chatzopoulos K, Papadopoulos VN, et al. Concurrent appendiceal and umbilical endometriosis: a case report and review of the literature. J Med Case Rep. 2014;8:258.

- 47. Fukuda H, Mukai H. Cutaneous endometriosis in the umbilical region: The usefulness of CD10 in identifying the interstitium of ectopic endometriosis. Journal of Dermatology. 2010;37(6):545-9.
- 48. Farooq U, Laureano AC, Miteva M, Elgart GW. Cutaneous endometriosis: diagnostic immunohistochemistry and clinicopathologic correlation. Journal of cutaneous pathology. 2011;38(6):525-8.
- 49. De Giorgi V, Massi D, Mannone F, Stante M, Carli P. Cutaneous endometriosis: non-invasive analysis by epiluminescence microscopy. Clin Exp Dermatol. 2003;28(3):315-7.
- 50. Kataria SP, Srivastava D, Singh G, Kala M, Yadav H, Sen R. Cutaneous endometriosis: Report on two different surgical presentations and the role of the Naviol use only. No other uses without permission.

  Journal of Gynecologic Surgery. 2013;29(6):339-41.
- 51. Lee A, Tran HT, Walters RF, Yee H, Rosenman K, Sanchez MR. Cutaneous umbilical endometriosis. Dermatology Online Journal. 2008;14(10).
- 52. Kimball KJ, Gerten KA, Conner MG, Richter HE. Diffuse endometritis in the setting of umbilical endometriosis: A case report. Journal of Reproductive Medicine for the Obstetrician and Gynecologist. 2008;53(1):49-51.
- 53. Meter JV, Bernardi JM, Malone J. Primary cutaneous endometriosis. Journal of the American Academy of Dermatology. 2013;68(4):AB59.
- 54. Elm MK, Twede JV, Turiansky GW. Primary cutaneous endometriosis of the umbilicus: A case report. Cutis. 2008;81(2):124-6.

- 55. Loh SH, Lew BL, Sim WY. Primary cutaneous endometriosis of umbilicus: A rare case report. Journal of Dermatology. 2014;41:108.
- 56. Kesici U, Yenisolak A, Kesici S, Siviloglu C. Primary cutaneous umbilical endometriosis. Medicinski arhiv. 2012;66(5):353-4.
- 57. Ploteau S, Malvaux V, Draguet AP. Primary umbilical adenomyotic lesion presenting as cyclical periumbilical swelling. Fertility and Sterility. 2007;88(6):1674-5.
- 58. Efremidou EI, Kouklakis G, Mitrakas A, Liratzopoulos N, Polychronidis AC. Primary umbilical endometrioma: A rare case of spontaneous abdominal wall endometriosis. International Journal of General Medicine. 2012;5:999-1002.
- 59. Dadhwal V, Gupta B, Dasgupta C, Shende U, Deka D. Primary umbilical Downloaded for Anonymous User (n/a) at Dokuz Eylül University For personal use only. No other uses without permission. endometriosis: a rare entity. Arch Gynecol Obstet. 2011;283 Suppl 1:119-20.
- 60. Khaled A, Hammami H, Fazaa B, Zermani R, Jilant SB, Kamoun MR. Primary umbilical endometriosis: A rare variant of extragenital endometriosis. Pathologica. 2008;100(6):473-5.
- 61. Minaidou E, Polymeris A, Vassiliou J, Kondi-Paphiti A, Karoutsou E, Katafygiotis P, et al. Primary umbilical endometriosis: Case report and literature review. Clinical and Experimental Obstetrics and Gynecology. 2012;39(4):562-4.
- 62. Cattrini B, Eisendle K. Primary umbilical endometriosis: Description of a case. Giornale Italiano di Dermatologia e Venereologia. 2014;149(4):471-3.
- 63. Bostancı MT, Avcı MA, Khurami FA, Çaparlar MA, Seki A. Primary umbilical endometriosis: Menstruating from the umbilicus. Turkderm Turkish Archives of Dermatology and Venereology. 2017;51(3):101-3.

- 64. Claas-Quax MJ, Ooft ML, Hoogwater FJH, Veersema S. Primary umbilical endometriosis. European Journal of Obstetrics Gynecology and Reproductive Biology. 2015;194:260-1.
- 65. Gin TJ, Gin AD, Gin D, Pham A, Cahill J. Spontaneous cutaneous endometriosis of the umbilicus. Case Reports in Dermatology. 2013;5(3):368-72.
- 66. Nguessan KL, Nguessan E, Mian DB, Guie P, Boni S. Spontaneous cutaneous umbilical endometriosis: a rare variant of extragenital endometriosis. Clin Exp Obstet Gynecol. 2014;41(4):486-8.
- 67. Bordel Gómez Ma T, Román Curto C, Cardeñoso Álvarez E, Santos Durán JC, Sánchez Estella J, Corral De La Calle M. Spontaneous cutaneous umbilical endometriosis. Actas Dermo-Sifiliograficas. 2006;97(10):666-8.

Downloaded for Anonymous User (n/a) at Dokuz Eylül University For personal use only. No other uses without permission.

- 68. Chatzikokkinou P, Thorfinn J, Angelidis IK, Papa G, Trevisan G. Spontaneous endometriosis in an umbilical skin lesion. Acta Dermatovenerologica Alpina, Pannonica et Adriatica. 2009;18(3):126-30.
- 69. Genovese G, Passoni E, Veraldi S, Nazzaro G. Ultrasonographic findings in primary umbilical endometriosis. Anais brasileiros de dermatologia. 2018;93(2):297-8.
- 70. Stojanovic M, Radojkovic M, Jeremic L, Zlatic A, Stanojevic G, Janjic D, et al. Umbilical endometriosis associated with large umbilical hernia. Case report. Chirurgia (Romania). 2014;109(2):267-70.
- 71. Bonab MZ, Nasrolahi S, Neghab N. Umbilical endometriosis associated with umbilical hernia. Pakistan Journal of Medical Sciences. 2011;27(2):471-3.

- 72. Razzi S, Rubegni P, Sartini A, De Simone S, Fava A, Cobellis L, et al. Umbilical endometriosis in pregnancy: a case report. Gynecol Endocrinol. 2004;18(2):114-6.
- 73. Kydd AR, Patel D, Schwarz J, Joseph D, Mitchell G, Thomas S, et al. Umbilical endometriosis mistaken for a keloid in a premenopausal woman of Caribbean descent. JAAD Case Reports. 2016;2(3):219-21.
- 74. Mizutani T, Sakamoto Y, Ochiai H, Maeshima A. Umbilical endometriosis with urachal remnant. Archives of Dermatology. 2012;148(11):1331-2.
- 75. Dessy LA, Buccheri EM, Chiummariello S, Gagliardi DN, Onesti MG. Umbilical endometriosis, our experience. In Vivo. 2008;22(6):811-6.
- 76. Hesami SMA, Parvizizadeh A, Ghasemi S. Umbilical endometriosis: A case Downloaded for Anonymous User (n/a) at Dokuz Eylül University For personal use only. No other uses without permission. report. Journal of Kermanshah University of Medical Sciences. 2017;21(2):83-6.
- 77. Al-Khalili AA, Billick R. Umbilical Endometriosis. Sultan Qaboos University medical journal. 2017;17(3):e371-e2.
- 78. Valenzuela N, Barnadas MA, Garces JR, Sancho FJ, Alomar A. Umbilical Endometrosis with Study of Hormonal Receptors. Medicina Cutanea Ibero-Latino-Americana. 2003;31(5):320-2.
- 79. Brătilă E, Ionescu OM, Badiu DC, Berceanu C, Vlădăreanu S, Pop DM, et al. Umbilical hernia masking primary umbilical endometriosis a case report. Romanian journal of morphology and embryology = Revue roumaine de morphologie et embryologie. 2016;57(2):825-9.

- 80. Messina Campanella A, Licherif S, Podda M, Poillucci G, Pisanu A. Umbilical hernia with primary umbilical endometriosis, description of the ablation and reconstruction with the Celtic cross technique. Hernia. 2017;21(2):S216.
- 81. Spaziani E, Di Filippo A, Picchio M, Briganti M, De Cristofano C, Ceci F, et al. Umbilical primary endometrioma. Case report. Il Giornale di chirurgia. 2009;30(5):230-3.
- 82. Moio M, Nele G. Umbilical Skin Endometriosis: Treatment, Reconstruction, and Differential Diagnosis. Dermatologic Surgery. 2017;43(3):449-52.
- 83. Al-Saad S, Al-Shinawi HM, Kumar MA, Brair AFI. Extra-gonadal Endometriosis: Unusual presentation. Bahrain Medical Bulletin. 2007;29(1):3-7.
- 84. Chrysostomou A, Branch SJ, Myamya NE. Primary umbilical endometriosis: To Downloaded for Anonymous User (n/a) at Dokuz Eylül University For personal use only. No other uses without permission. scope or not to scope? South African Journal of Obstetrics and Gynaecology.

  2017;23(3):89-92.
- 85. Abramowicz S, Pura I, Vassilieff M, Auber M, Ness J, Denis MH, et al. [Umbilical endometriosis in women free of abdominal surgical antecedents]. J Gynecol Obstet Biol Reprod (Paris). 2011;40(6):572-6.
- 86. De Carvalho BR, Rosa e Silva JC, Rosa e Silva AC, Barbosa HF, Poli Neto OB, Reis FJ, et al. Umbilical endometriosis without previous pelvic surgery. Revista Brasileira de Ginecologia e Obstetricia. 2008;30(4):167-70.
- 87. Teh WT, Vollenhoven B, Harris PI. Umbilical endometriosis, a pathology that a gynecologist may encounter when inserting the Veres needle. Fertility and Sterility. 2006;86(6):1764.e1-.e2.

- 88. Fedele L, Frontino G, Bianchi S, Borruto F, Ciappina N. Umbilical endometriosis: A radical excision with laparoscopic assistance. International Journal of Surgery. 2010;8(2):109-11.
- 89. Romera-Barba E, Castañer-Ramón-Llín J, Sánchez Pérez A, Navarro-García I, Rueda-Pérez JM, Cano Maldonado AJ, et al. Primary umbilical endometriosis.

  Presentation of 6 cases. Revista Hispanoamericana de Hernia. 2014;2(3):105-10.
- 90. Chiang DT, Teh WT. Cutaneous endometriosis--Surgical presentations of a gynaecological condition. Australian family physician. 2006;35(11):887-8.
- 91. Zanatta A, Gomes JA, Polcheira PA, Sousa JS, Oliveira Jr JG, Amaral JG. Rare association between inguinal and umbilical endometriosis in a patient without previous surgery. Journal of Minimally Invasive Gynecology. 2015;22(6):S54.

  Downloaded for Anonymous User Por personal use only.

Downloaded for Anonymous User (n/a) at Dokuz Eylül University For personal use only. No other uses without permission.

- 92. Hartigan CM, Holloway BJ. MR imaging features of endometriosis at the umbilicus. British Journal of Radiology. 2005;78(932):755-7.
- 93. Tapia G, Meza E, Villagrán B, Sazunic I. Spontaneous cutaneous endometriosis. Piel. 2018;33(1):67-9.
- 94. Buljan M, Arzberger E, Šitum M, Franceschi N, Zalaudek I. The use of dermoscopy in differentiating Sister Mary Joseph nodule and cutaneous endometriosis. Australasian Journal of Dermatology. 2018.
- 95. Avellanet YR, Koh C. Primary infertility associated with abdominal wall, bowel, and pelvic endometriosis. Journal of Gynecologic Surgery. 2011;27(1):45-7.

- 96. Özgür Günay M, Ergelen R, Dulundu E, Eren SF, Bagci P. Polypoid endometriosis of the extrahepatic bile duct, mimicking Klatskin tumour. Virchows Archiv. 2017;471(1):S129.
- 97. Iafrate F, Ciolina M, Iannitti M, Baldassari P, Pichi A, Rengo M, et al. Gallbladder and muscular endometriosis: A case report. Abdominal Imaging. 2013;38(1):120-4.
- 98. Benchekroun A, Nouini Y, Zennoud M, Iken A, Ould Jdoud C. Renal endometriosis. A case report. Annales d'Urologie. 2001;35(5);266-9.
- 99. Dutta P, Bhat MH, Bhansali A, Kumar V. A young women with endometriosis of kidney. Saudi Medical Journal. 2006;27(2):244-6.
- 100. Cheng CH, Kuo HC, Su B. Endometriosis in a kidney with focal Downloaded for Anonymous User (n/a) at Dokuz Eylül University For personal use only. No other uses without permission. xanthogranulomatous pyelonephritis and a perinephric abscess. BMC research notes.

  2015;8:591.
- 101. Jiang YH, Kuo HC, Hsu YH. Renal endometriosis mimicking an angiomyolipoma. Urological Science. 2013;24(1):24-6.
- 102. Gupta K, Rajwanshi A, Srinivasan R. Endometriosis of the kidney: Diagnosis by fine-needle aspiration cytology [3]. Diagnostic Cytopathology. 2005;33(1):60-1.
- 103. Tabakin AL, Dutton JL, Fatima A, Sadimin E, Jang TL. Polypoid Endometriosis Presenting as a Renal Cortical Tumor. Urology. 2018;119:e5-e7.
- 104. Wittersheim A, Casnedi S, Croce S, Renard C, Obringer L, Neuville A. Renal angiomyolipoma associated with endometriosis. Virchows Archiv. 2010;457(2):249.
- 105. Dirim A, Celikkaya S, Aygun C, Caylak B. Renal endometriosis presenting with a giant subcapsular hematoma: case report. Fertility and Sterility. 2009;92(1):391.e5-.e7.

- 106. Yang J, Song R, Xu C, Zhang S, Zhang W. Renal endometriosis tends to be misdiagnosed as renal tumor: a rare case report. International surgery. 2015;100(2):376-80.
- 107. Badri AV, Jennings R, Patel P, Eun DD. Renal Endometriosis: The Case of an Endometrial Implant Mimicking a Renal Mass. Journal of Endourology Case Reports. 2018;4(1):176-8.
- 108. Zhao H, Li Y, Cao D. An uncommon cystic lesion of the liver. Gastroenterology. 2014;146(3):e8-e9.
- 109. Goldsmith PJ, Ahmad N, Dasgupta D, Campbell J, Guthrie JA, Lodge JP. Case

  hepatic endometriosis: a continuing diagnostic dilemma. HPB surgery: a world journal of

  hepatic, pancreatic and biliary surgery. 2009;2009:407206.

  Downloaded for Anonymous User (n/a) at Dokuz Eylül University
  For personal use only. No other uses without permission.
- 110. Huang WT, Chen WJ, Chen CL, Cheng YF, Wang JH, Eng HL. Endometrial cyst of the liver: A case report and review of the literature. Journal of Clinical Pathology.
- 111. Tuech JJ, Rousselet MC, Boyer J, Descamps P, Arnaud JP, Ronceray J. Endometrial cyst of the liver: Case report and review. Fertility and Sterility. 2003;79(5):1234-6.

2002;55(9):715-7.

- 112. Hsu M, Terris B, Wu TT, Zen Y, Eng HL, Huang WT, et al. Endometrial cysts within the liver: A rare entity and its differential diagnosis with mucinous cystic neoplasms of the liver. Human Pathology. 2014;45(4):761-7.
- 113. Bohra AK, Diamond T. Endometrioma of the liver. International Journal of Clinical Practice. 2001;55(4):286-7.

- 114. Kouto Fichet G, Aubé C, Lebigot J, Pessaux P, Rousselet MC, Caron C. Endometriotic cyst of the liver: A case report. Journal de Radiologie. 2004;85(2 I):124-7.
- 115. De Riggi MA, Fusco F, Marino G, Izzo A. Giant endometrial cyst of the liver: a case report and review of the literature. Il Giornale di chirurgia. 2016;37(2):79-83.
- 116. Inal M, Biçakçi K, Soyupak S, Oğuz M, Özer C, Demirbaş Ö, et al. Hepatic endometrioma: A case report and review of the literature. European Radiology. 2000;10(3):431-4.
- 117. Rivkine E, Jakubowicz D, Marciano L, Polliand C, Poncelet C, Ziol M, et al. Hepatic endometrioma: A case report and review of the literature: Report of a case. Surgery Today. 2013;43(10):1188-93.

Downloaded for Anonymous User (n/a) at Dokuz Eylül University For personal use only. No other uses without permission.

- 118. Cantos Pallarés M, López Andújar R, Montalvá Orón EM, Castillo Ferrer MC, Rayón Martín M. Hepatic endometrioma. An update and new approaches. Cirugía española. 2014;92(3):212-4.
- 119. Roesch-Dietlen F, Jiménez-García A, Pérez-Morales A, Grube-Pagola P, Ramírez-Cervantes KL, Remes-Troche JM. Hepatic endometriosis. Annals of Hepatology. 2011;10(3):347-8.
- 120. Hertel JD, Guimaraes M, Yang J. Hepatic endometriosis diagnosed by liquid-based cytology: A Case Report. Diagnostic Cytopathology. 2014;42(5):441-4.
- 121. Asran M, Rashid A, Szklaruk J. Hepatic endometriosis mimicking metastatic disease: A case report and review of the literature. Journal of Radiology Case Reports. 2010;4(11):26-31.

- 122. Reid GD, Kowalski D, Cooper MJW, Kaloo P. Hepatic endometriosis: A case report and review of the literature. Australian and New Zealand Journal of Obstetrics and Gynaecology. 2003;43(1):87-9.
- 123. Liu K, Zhang W, Liu S, Dong B, Liu Y. Hepatic endometriosis: A rare case and review of the literature. European Journal of Medical Research. 2015;20(1).
- 124. Fluegen G, Jankowiak F, Zacarias Foehrding L, Kroepil F, Knoefel WT, Topp SA. Intrahepatic endometriosis as differential diagnosis: Case report and literature review.

  World Journal of Gastroenterology. 2013;19(29):4818-22.
- 125. Nezhat C, Kazerooni T, Berker B, Lashay N, Fernandez S, Marziali M.

  Laparoscopic management of hepatic endometriosis: Report of two cases and review of the literature. Journal of Minimally Invasive Gynecology. 2005;12(3):196-200 or personal use only. No other uses without permission.
- 126. Khan AW, Craig M, Jarmulowicz M, Davidson BR. Liver tumours due to endometriosis and endometrial stromal sarcoma. HPB. 2002;4(1):43-5.
- 127. Carbone A, Prete FP, Sofo L, Alfieri S, Rotondi F, Zannoni GF, et al.

  Morphological and immunohistochemical characterization of an endometriotic cyst of the liver: Diagnostic approach to endometriosis [6]. Histopathology. 2004;45(4):420-2.
- 128. Girlanda R, Howard ER, Heaton ND. Peri-hepatic endometriosis. International Journal of Gynecology and Obstetrics. 2005;88(3):338-9.
- 129. Theodosopoulos T, Yiallourou AI, Hatzipappas J, Koutoulidis V, Dadnios N, Contis J. Right-shoulder pain: An unusual sign of hepatic endometriosis. Journal of Gynecologic Surgery. 2014;30(6):383-5.

- 130. Athanasias P, Rzyska E, Ind T. Surgical management of liver and diaphragmatic endometriosis. Case report illustrating the treatment challenges. Gynecological Surgery. 2011;8:S113-S4.
- 131. Monrad-Hansen PW, Buanes T, Solveig Young V, Langebrekke A, Qvigstad E. Endometriosis of the Pancreas. Journal of Minimally Invasive Gynecology. 2012;19(4):521-3.
- 132. Mederos MA, Villafañe N, Dhingra S, Farinas C, McElhany A, Fisher WE, et al. Pancreatic endometrial cyst mimics mucinous cystic neoplasm of the pancreas. World Journal of Gastroenterology. 2017;23(6):1113-8.
- 133. Oishi M, Hashida H, Yuba Y, Takabayashi A. Pancreatic endometrial cyst:

  Report of a case. Surgery Today. 2011;41(7):1011-5.

  Downloaded for And For personal For personal For personal For personal Page 1915.

Downloaded for Anonymous User (n/a) at Dokuz Eylül University For personal use only. No other uses without permission.

- 134. Fukuoka M, Kurihara M, Haga T, Ebana H, Kataoka H, Mizobuchi T, et al. Clinical characteristics of catamenial and non-catamenial thoracic endometriosis-related pneumothorax. Respirology. 2015;20(8):1272-6.
- 135. Haga T, Kataoka H, Ebana H, Otsuji M, Seyama K, Tatsumi K, et al. Thoracic endometriosis-related pneumothorax distinguished from primary spontaneous pneumothorax in females. Lung. 2014;192(4):583-7.
- 136. Kurihara M, Kataoka H, Mizobuchi T. Why does catamenial pneumothorax cause frequent postoperative recurrence? Interactive Cardiovascular and Thoracic Surgery. 2014;18:S61.
- 137. Kawaguchi Y, Hanaoka J, Ohshio Y, Igarashi T, Okamoto K, Kaku R, et al. Diagnosis of thoracic endometriosis with immunohistochemistry. Journal of Thoracic Disease. 2018;10(6):3468-72.

- 138. Bobbio A, Canny E, Mansuet Lupo A, Lococo F, Legras A, Magdeleinat P, et al. Thoracic Endometriosis Syndrome Other Than Pneumothorax: Clinical and Pathological Findings. Ann Thorac Surg. 2017;104(6):1865-71.
- 139. Nezhat C, Main J, Paka C, Nezhat A, Beygui RE. Multidisciplinary treatment for thoracic and abdominopelvic endometriosis. JSLS: Journal of the Society of Laparoendoscopic Surgeons / Society of Laparoendoscopic Surgeons. 2014;18(3).
- 140. Brandolini J, Salvi M, Grani G, Alifano M, Lucchi A, P. B, et al. Catamenial pneumothorax: Our experience. European Surgical Research. 2010;45(3-4):243-4.
- 141. Rousset P, Gregory J, Rousset-Jablonski C, Hugon-Rodin J, F. RJ, Chapron C, et al. MR diagnosis of diaphragmatic endometriosis. European Radiology.
   2016;26(11):3968---77.

Downloaded for Anonymous User (n/a) at Dokuz Eylül University For personal use only. No other uses without permission.

- 142. Ouede R, Alexandre BD, Gregoire AK, Kohou-Kone L, N'guessan E, Kouacou MG, et al. Pneumothorax catamenial. Results of 18 cases operas. Pneumothorax catamenial: Resultats de 18 cas opérés. 2018;30.
- 143. Ghigna MR, Mercier O, Mussot S, Fabre D, Fadel E, Dorfmuller P, et al. Thoracic endometriosis: Clinicopathologic updates and issues about 18 cases from a tertiary referring center. Annals of Diagnostic Pathology. 2015;19(5):320-5.
- 144. Alifano M, Jablonski C, Kadiri H, Falcoz P, Gompel A, Camilleri-Broet S, et al. Catamenial and noncatamenial, endometriosis-related or nonendometriosis- related pneumothorax referred for surgery. American Journal of Respiratory and Critical Care Medicine. 2007;176(10):1048---53.

- 145. Bobek V, Kiss I, Maly V, Lischke R, Schutzner J, Stanek I, et al. Circulating endometrial cells: New tools for diagnosis of pneumothorax in patients with inapparent endometriosis. Interactive Cardiovascular and Thoracic Surgery. 2017;25:i31.
- 146. Reed CE. Catamenial pneumothorax: Retrospective study of surgical treatment: Invited commentary. Annals of Thoracic Surgery. 2003;75(2):381.
- 147. Bubak J, Roviglione G, Clarizia R, Mautone D, Bruni F, Terzi A, et al.

  Diaphragmatic endometriosis-endoscopic management based on 12-year retrospective study. Journal of Minimally Invasive Gynecology. 2017;24(7):S110.
- 148. Yu JH, Lin XY, Wang L, Liu Y, Fan CF, Zhang Y, et al. Endobronchial endometriosis presenting as central-type lung cancer: a case report. Diagnostic pathology. 2013;8:53.

Downloaded for Anonymous User (n/a) at Dokuz Eylül University For personal use only. No other uses without permission.

- 149. Singh K, Agarwal S, Bishay E, Trotter S, H. MA. Catamenial hemoptysis. American Journal of Respiratory and Critical Care Medicine. 2013;187(6):658.
- 150. Shiota Y, Umemura S, Arikita H, Horita N, Hiyama J, Ono T, et al. A case of parenchymal pulmonary endometriosis, diagnosed by cytologic examination of bronchial washing. Respiration. 2001;68(4):439.
- 151. Bodner K, Zauner M, Bodner-Adler B, Spängler B, Grünberger W, Wierrani F. Parenchymatous pulmonary endometriosis Metastases of a low-grade endometrial stromal sarcoma? Medical Hypotheses. 2003;61(5-6):651---3.
- 152. Fujimoto K, Kasai H, Suga M, Sugiura T, Terada J, Suzuki H, et al. Pulmonary endometriosis which probably occurred through hematogenous metastasis after artificial abortion. Internal Medicine. 2017;56(11):1405-8.

- 153. Kim CJ, Nam HS, Lee CY, Yum HK, Yang SH, Seo KH, et al. Catamenial hemoptysis: A nationwide analysis in Korea. Respiration. 2010;79(4):296-301.
- 154. Huang H, Li C, Zarogoulidis P, Darwiche K, Machairiotis N, Yang L, et al. Endometriosis of the lung: Report of a case and literature review. European Journal of Medical Research. 2013;18(1).
- 155. Derman AY, Sperling D, Merav A, Jain VR, Levin M, Jana S, et al. Endometrioma presenting as a cavitary lung mass with intense 18F-FDG uptake on PET-CT. Journal of Thoracic Imaging. 2007;22(2):172---5.
- 156. Kim KW, Lee JI, Kim EY, Kim H, Lee SH, Kang SM, et al. A rare presentation of catamenial hemoptysis as a solitary pulmonary nodule. Emergency Radiology.
  2015;22(2):207-9.
  Downloaded for Anonymous User (n/a) at Dokuz Eylül University For personal use only. No other uses without permission.
- 157. Zabel F, Bittmann I, Strauss A, Kümper C, Schem C, Jonat W, et al. A rare presentation of an isolated stromal compartment endometriosis of the lung: A variation that may mimic metastases of a low malignant stromal sarcoma. Archives of Gynecology

and Obstetrics. 2010;282:S251.

- 158. Sanada T, Park J, Hagiwara M, Ikeda N, Nagai T, Matsubayashi J, et al. CT and MRI findings of bronchopulmonary endometriosis: a case presentation. Acta Radiologica Open. 2018;7(10).
- 159. Gruber-Moesenbacher U. Unusual cause of hemoptysis in a 49-year old female patient. Virchows Archiv. 2013;463(2):238.
- 160. Athwal P, Patel K, Hassani C, Bahadori S, Nardi P. A case of multisystem endometriosis. Journal of Radiology Case Reports. 2013;7(10):1-6.

- 161. Lee CH, Huang YC, Huang SF, Wu YK, Kuo KT. Thoracic endometriosis: Rare presentation as a solitary pulmonary nodule with eccentric cavitations. Thorax. 2009;64(10):919-20.
- 162. Lu MS, Liu YH, Wu YC, Hsieh MJ, Liu HP. What we see is not what we get in catamenial haemoptysis. International Journal of Clinical Practice. 2006;60(2):232-3.
- 163. Inoue T, Kurokawa Y, Kaiwa Y, Abo M, Takayama T, Ansai M, et al. Video-assisted thoracoscopic surgery for catamenial hemoptysis. Chest. 2001;120(2):655-8.
- 164. Fang HY, Jan CI, Chen CK, Tzu-Liang WC. Catamenial pneumothorax due to bilateral pulmonary endometriosis. Respiratory Care. 2012;57(7):1182---5.
- 165. Park G, Oh J, Choi J, Rho J, Kim E. A case of catamenial hemoptysis with pelvic Downloaded for Anonymous User (n/a) at Dokuz Eylül University For personal use only. No other uses without permission. endometriosis on uterine serosa treated with vats and laparoscopic surgery. American

  Journal of Respiratory and Critical Care Medicine. 2010;181(1).
- 166. Poh CL, Yan TD, Vallely MP, Bannon PG, McCaughan BC. Pulmonary parenchymal endometriosis presenting as bilateral pneumothoraces. Journal of Obstetrics and Gynaecology. 2011;31(5):452---8.
- 167. Chung SY, Kim SJ, Kim TH, Ryu WG, Park SJ, Lee DY, et al. Computed tomography findings of pathologically confirmed pulmonary parenchymal endometriosis. J Comput Assist Tomogr. 2005;29(6):815-8.
- 168. Vilos GA, Hollett-Caines J, Abu-Rafea B, Ahmad R, Mazurek MF. Resolution of Catamenial Epilepsy after Goserelin Therapy and Oophorectomy: Case Report of Presumed Cerebral Endometriosis. Journal of Minimally Invasive Gynecology. 2011;18(1):128-30.

- 169. Scott WW, Ray B, Rickert KL, Madden CJ, Raisanen JM, Mendelsohn D, et al. Functional müllerian tissue within the conus medullaris generating cyclical neurological morbidity in an otherwise healthy female. Child's Nervous System. 2014;30(4):717-21.
- 170. Sahu RN, Tungaria A, Pal L, Kumar R. Endometriosis of conus medullaris: A case report. British Journal of Neurosurgery. 2013;27(6):842-4.
- 171. Dongxu Z, Fei Y, Xing X, Bo-Yin Z, Qingsan Z. Low back pain tied to spinal endometriosis. European Spine Journal. 2014;23(SUPPL.2):S214-S7.
- 172. Steinberg JA, Gonda DD, Muller K, Ciacci JD. Endometriosis of the conus medullaris causing cyclic radiculopathy: Case report. Journal of Neurosurgery: Spine. 2014;21(5):799-804.

Downloaded for Anonymous User (n/a) at Dokuz Eylül University
For personal use only. No other uses without permission.

ii G, Seracchioli R. A

- 173. Mignemi G, Facchini C, Raimondo D, Montanari G, Ferrini G, Seracchioli R. A Case Report of Nasal Endometriosis in a Patient Affected by Behcet's Disease. Journal of Minimally Invasive Gynecology. 2012;19(4):514-6.
- 174. Nagamoto Y, Hashimoto N, Kakunaga S, Ueda T, Tomita Y, Yoshikawa H. Endometriosis in the deltoid muscle: A case report. European Journal of Orthopaedic Surgery and Traumatology. 2012;22(6):497-500.
- 175. Yao S, Zhao Y, Tan H. Extrapelvic cystic endometrioma presenting deep inside gluteal muscles. Journal of Minimally Invasive Gynecology. 2014;21(6):S38-S9.
- 176. Guida M, Greco E, Di Spiezio Sardo A, Borriello M, Morra I, Nappi C. Isolated Extrapelvic Endometriosis of the Gluteal Muscle. Journal of Minimally Invasive Gynecology. 2009;16(1):95-7.

- 177. Osório F, Alves J, Pereira J, Magro M, Barata S, Guerra A, et al. Obturator Internus Muscle Endometriosis with Nerve Involvement: a Rare Clinical Presentation. Journal of Minimally Invasive Gynecology. 2018;25(2):330-3.
- 178. Domínguez-Páez M, De Miguel-Pueyo LS, Medina-Imbroda JM, González-García L, Moreno-Ramírez V, Martín-Gallego A, et al. Sciatica secondary to extrapelvic endometriosis affecting the piriformis muscle. Case report. Neurocirugia. 2012;23(4):170-4.
- 179. Fambrini M, Andersson KL, Campanacci DA, Vanzi E, Bruni V, Buccoliero AM, et al. Large-Muscle Endometriosis Involving the Adductor Tight Compartment: Case Report. Journal of Minimally Invasive Gynecology. 2010;17(2):258-61.
- 180. Ding Y, Gibbs J, Xiong G, Guo S, Raj S, Bui MM. Endometriosis mimicking softinly. No other uses without permission. tissue neoplasms: A potential diagnostic pitrall. Cancer Control. 2017;24(1):83-8.
- 181. Pham M, Sommer C, Wessig C, Monoranu CM, Pérez J, Stoll G, et al. Magnetic resonance neurography for the diagnosis of extrapelvic sciatic endometriosis. Fertility and Sterility. 2010;94(1):351.e11-.e14.
- 182. Yekeler E, Kumbasar B, Tunaci A, Barman A, Bengisu E, Yavuz E, et al. Cyclic sciatica caused by infiltrative endometriosis: MRI findings. Skeletal Radiology. 2004;33(3):165-8.
- 183. Choi SW, Lee HN, Kang SJ, Kim HO. A case of cutaneous endometriosis developed in postmenopausal woman receiving hormonal replacement. Journal of the American Academy of Dermatology. 1999;41(2 II):327-9.

- 184. Pandey N, Qayoom S, Sagar M, Goel MM. A rare case report of cutaneous endometriosis over arm diagnosed by fine needle aspiration cytology. Diagnostic Cytopathology. 2019;47(2):144-6.
- 185. Beavis AL, Matsuo K, Grubbs BH, Srivastava SA, Truong CM, Moffitt MN, et al. Endometriosis in para-aortic lymph nodes during pregnancy: Case report and review of literature. Fertility and Sterility. 2011;95(7):2429.e9-.e13.
- 186. Fukuoka M, Kurihara M, Haga T, Ebana H, Kataoka H, Mizobuchi T, et al. Clinical characteristics of catamenial and non-catamenial thoracic endometriosis-related pneumothorax. Respirology. 2015;20(8):1272-6.
- 187. Woodward PJ, Sohaey R, Mezzetti TP, Jr. Endometriosis: radiologic-pathologic correlation. Radiographics. 2001;21(1):193-216; questionnaire 88-94. Downloaded for Anonymous User (n/a) at Dokuz Eylül University For personal use only. No other uses without permission.
- 188. Rousset-Jablonski C, Alifano M, Plu-Bureau G, Camilleri-Broet S, Rousset P, Regnard JF, et al. Catamenial pneumothorax and endometriosis-related pneumothorax: clinical features and risk factors. Hum Reprod. 2011;26(9):2322-9.
- 189. Pankratjevaite L, Samiatina-Morkuniene D. A case report of thoracic endometriosis A rare cause of haemothorax. Int J Surg Case Rep. 2017;33:139-42.

#### Figure's legend

(Extrapelvic endometriosis[All Fields] OR neural[All Fields] OR ("diaphragm"[MeSH Terms] OR "diaphragm"[All Fields] OR "diaphragmatic"[All Fields]) OR ("pancreas"[MeSH Terms] OR "pancreas"[All Fields] OR "pancreatic"[All Fields]) OR extrapelvic[All Fields] OR hepatic[All Fields] OR ("lung"[MeSH Terms] OR "lung"[All Fields] OR "pulmonary"[All Fields]) OR ("pleura"[MeSH Terms] OR "pleura"[All Fields] OR "pleural"[All Fields]) OR ("blood vessels"[MeSH Terms] OR ("blood"[All Fields] AND "vessels"[All Fields]) OR "blood vessels"[All Fields] OR "vascular"[All Fields]) OR ("groin"[MeSH Terms] OR "groin"[All Fields] OR "inguinal"[All Fields]) OR ("diaphragm"[MeSH Terms] OR "diaphragm"[All Fields] OR "contraceptive devices, female" [MeSH Terms] OR ("contraceptive" [All Fields] AND "devices" [All Fields] AND "female" [All Fields]) OR "female contraceptive devices"[All Fields]) OR ("diaphragm"[MeSH Terms] OR "diaphragm"[All Fields] OR "diaphragms"[All Fields] OR "contraceptive devices, female"[MeSH Terms] OR ("contraceptive"[All Fields] AND "devices"[All Fields] AND "female"[All Fields]) OR "female contraceptive devices"[All Fields]) OR "Respiratory Diaphragm"[All Fields] OR ("diaphragm"[MeSH Terms] OR "diaphragm"[All Fields] OR ("diaphragm"[All Fields] AND "respiratory"[All Fields])) OR ("diaphragm"[MeSH Terms] OR "diaphragm"[All Fields] OF ("diaphragms"[All Fields] AND "respiratory"[All Fields])) OR ("diaphragm"[MeSH Terms] OR "diaphragm"[All Fields] OR ("respiratory"[All Fields] AND diaphragms"[All Fields])) OR ("pancreas"[MeSH Terms] OR "pancreas"[All Fields]) OR ("liver"[MeSH Terms] OR" "liver"[All Fields]) OR ("liver"[MeSH Terms] OR "liver"[All Fields] OR "livers"[All Fields]) OR ("lung"[MeSH Terms] OR "lung"[All Fields]) OR "Central Nervous System"[All Fields] OR "Central Nervous Systems"[All Fields] OR "Nervous System, Central"[All Fields] OR ("central nervous system"[MeSH Terms] OR ("central"[All Fields] AND leaded for Appropriate User (n/a) at Dokuz Eylül University if or personal use only. No other uses without permission. Fields] AND "system"[All Fields]) OR "central nervous system"[All Fields] OR ("nervous"[All Fields] AND "systems"[All Fields] AND "central"[All Fields])) OR ("central nervous system"[MeSH Terms] OR ("central"[All Fields] AND "nervous"[All Fields] AND "system"[All Fields]) OR "central nervous system"[All Fields] OR ("systems"[All Fields] AND "central"[All Fields] AND "nervous"[All Fields])) OR "Cerebrospinal Axis"[All Fields] OR ("central nervous system"[MeSH Terms] OR ("central"[All Fields] AND "nervous"[All Fields] AND "system"[All Fields]) OR "central nervous system"[All Fields] OR ("axi"[All Fields] AND "cerebrospinal"[All Fields])) OR ("central nervous system"[MeSH Terms] OR ("central"[All Fields] AND "nervous" [All Fields] AND "system" [All Fields]) OR "central nervous system" [All Fields] OR ("axis" [All Fields] AND "cerebrospinal"[All Fields])) OR ("central nervous system"[MeSH Terms] OR ("central"[All Fields] AND "nervous"[All Fields] AND "system"[All Fields]) OR "central nervous system"[All Fields] OR ("cerebrospinal"[All Fields] AND "axi"[All Fields])) OR "Blood Vessels"[All Fields] OR "Blood Vessels"[All Fields] OR ("blood vessels"[MeSH Terms] OR ("blood"[All Fields] AND "vessels"[All Fields]) OR "blood vessels"[All Fields] OR ("vessel"[All Fields] AND "blood"[All Fields])) OR "Vessels, Blood"[All Fields] AND ("groin"[MeSH Terms] OR "groin"[All Fields]) OR ("groin"[MeSH Terms] OR "groin"[All Fields] OR "groins" [All Fields]) OR ("cicatrix" [MeSH Terms] OR "cicatrix" [All Fields]) OR ("cicatrix" [MeSH Terms] OR "cicatrix"[All Fields] OR "scar"[All Fields]) OR ("cicatrix"[MeSH Terms] OR "cicatrix"[All Fields] OR "scars"[All Fields]) OR ("cicatrix"[MeSH Terms] OR "cicatrix"[All Fields] OR "cicatrization"[All Fields]) OR ("cicatrix"[MeSH Terms] OR "cicatrix"[All Fields] OR "scarring" [All Fields]) OR "Abdominal Wall" [All Fields] OR "Wall, Abdominal" [All Fields] OR "Pericardium" [All Fields] OR "Nasolacrimal" [All Fields] OR "Ophtalmologic" [All Fields] OR "Soft tissue" [All Fields] OR "Skeletal muscle" [All Fields] OR "Kidney" [All Fields] OR "Spinal cord" [All Fields] OR "Lumbar spine" [All Fields] OR "Skin" [All Fields] OR "Cutaneous"[All Fields] AND (("endometriosis"[MeSH Terms] OR "endometriosis"[All Fields]) OR ("endometriosis"[MeSH Terms] OR "endometriosis"[All Fields]) OR ("endometriosis"[MeSH Terms] OR "endometriosis"[All Fields] OR "endometrioma"[All Fields]) OR ("endometriosis"[MeSH Terms] OR "endometriosis"[All Fields] OR "endometriomas"[All Fields])) AND (("1999/01/01"[PDAT]: "2019/12/31"[PDAT]) AND "humans"[MeSH Terms]).

Figure 1 - Search strategy

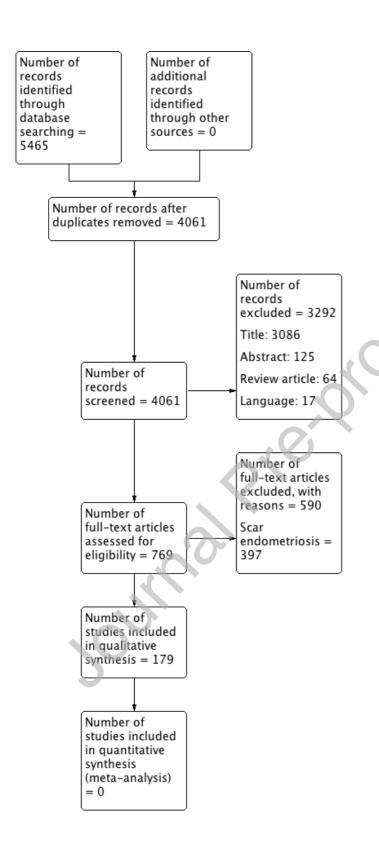

Downloaded for Anonymous User (n/a) at Dokuz Eylül University For personal use only. No other uses without permission.

Figure 2 - Flowchart of systematic review on extra-pelvic endometriosis

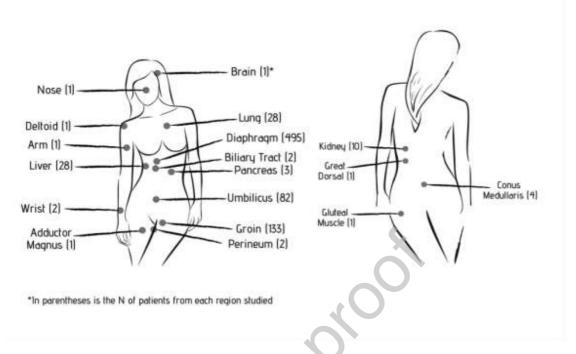

Downloaded for Anonymous User (n/a) at Dokuz Eylül University For personal use only. No other uses without permission.

Figure 3- Extra-pelvic reported sites of endometriosis

#### Table's legend

Table 1 – Quality assessment of case series, case-control and accuracy studies included in this systematic review

Numbers refers to each question of quality assessment questionnaires. Study Quality

Assessment Tool was utilized according to the study design to assess the quality of observational studies (<a href="https://www.nhlbi.nih.gov/health-topics/study-quality-assessment-tools">https://www.nhlbi.nih.gov/health-topics/study-quality-assessment-tools</a>) while the Quality Assessment Tool for Diagnostic Accuracy (<a href="https://www.bristol.ac.uk/population-health-sciences/projects/quadas">https://www.bristol.ac.uk/population-health-sciences/projects/quadas</a>).

Y: yes; N: no; CD: cannot determine; NA: not applicable; NR: not reported

#### Table 2 - Studies on abdominal endometriosis

Downloaded for Anonymous User (n/a) at Dokuz Eylül University For personal use only. No other uses without permission.

Rectus abdominis muscle (4 cases), Subcutanous tissue (2 cases), Transversalis muscle (1 case), Pyramidalis muscle (1 case), Pre peritoneal fat (1 case), Unspecified (3 cases).

Ballbladder (one case) and extra-hepatic bile duct (one case). FNA: fine needle aspiration; MRI:

Magnetic Resonance imaging; CT: Computed Tomography; COC: combined oral contraceptive;

GnRHa: Gonadotropin Releasing Hormone Agonist

### Table 3 - Studies on thoracic endometriosis

VATS: Thoracoscopy, MRI: Magnetic Resonance Imaging; CT: Computed Tomography, GnRHa: Gonadotropin Releasing Hormone Agonists; NR: not reported

\*These lesions can occur simultaneously in the same patient

#### Table 4 - Studies on non-abdominal rare sites of endometriosis

GnRHa: Gonadotrophin releasing agonist; BSO: bilateral salpingoophorectomy; \*Sites involved by endometriosis: Deltoid muscle (1), Dorsal skin (1), Gluteal (2), Obturator internus muscle and nerve (1), Piriform muscle (1), Adductor magnus muscle (1), Arm (1), Wrist (1), Gastrocnemius (1).

Table 1 – Quality assessment of case series, case-control and accuracy studies included in this systematic review

Lead author, year	1	2	3	4	5	6	7	8	9	10	11	12	13	14	Study Design	Quality
Rousset P, 2016	Υ	Y	N	N	Υ	Υ	Υ	Y	Y	Y	Υ	N	Y	Υ	Diagnostic accuracy	good
Fukuoka M, 2015	Υ	Υ	N	Υ	Υ	Υ	NA	N	Υ	Y	N	N	-	-	Case control	fair
Haga T, 2015	Υ	Υ	N	Υ	Υ	Υ	NA	N	Υ	Y	N	N	-	-	Case control	fair
Mourra N, 2015	Υ	Υ	Υ	Υ	Υ	Υ	N	N	Y	X	-	-	Dov.	vnloaded For p	fo <b>Case</b> ymous Us personal use only. N Series	er <b>good</b> Dokuz Eylül U No other uses without perr
Kurihara M, 2014	Υ	N	NR	NR	Υ	Y	N	N	N	-	-	-	-	-	Case series	poor
Kawaguchi Y, 2018	Υ	Υ	Υ	Υ	Y	Υ	Y	Υ	Y	-	-	-	-	-	Case series	good
Bobbio A, 2017	Υ	Υ	Υ	Y	Y	Υ	Υ	N	Y	-	-	-	-	-	Case series	good
Brandolini J, 2010	Υ	Υ	Y	Y	Υ	Υ	Υ	N	N	-	-	-	-	-	Case series	good
Ouede R, 2018	Υ	Y	Y	Υ	Υ	N	Υ	N	Y	-	-	-	-	-	Case series	good
Ghina M, 2015	Υ	Y	Y	Υ	Υ	Y	Υ	N	Y	-	-	-	-	-	Case series	good
Alifano, 2007	Υ	Υ	Y	Υ	Υ	Y	Υ	N	Y	-	-	-	-	-	Case series	good
Bobek V, 2017	Υ	N	NR	NR	Υ	N	NA	N	N	-	-	-	-	-	Case series	poor
Bagan P, 2003	Υ	Υ	Υ	Υ	Υ	Υ	Υ	Υ	Υ	-	-	-	-	-	Case series	good
Bubak J, 2017	Υ	Υ	Υ	Υ	Υ	Υ	Υ	N	N	-	-	-	-	-	Case	fair

															series	
Miyazaki K, 2017	Υ	Y	Υ	Υ	N	N	Υ	N	N	-	-	-	-	-	Case series	poor

Numbers refers to each question of quality assessment questionnaires. Study Quality Assessment Tool was utilized according to the study design to assess the quality of observational studies (https://www.nhlbi.nih.gov/health-topics/study-quality-assessment-tools) while the Quality Assessment Tool for Diagnostic Accuracy (https://www.bristol.ac.uk/population-health-sciences/projects/quadas).

Y: yes; N: no; CD: cannot determine; NA: not applicable; NR: not reported.

Table 2 – Studies on abdominal endometriosis

Site	Studies	N	Age (median)	Symptoms	Preoperative evaluation	Treatment Options
Parietal					0,	
Umbilicus	59	82	37.8±6.8	Palpable Mass (221/223) Cyclic Pain (76/107) Acyclic Pain (36/110)	US (50/120) MRI (22/120) CT (15/120)	Surgery (222/230) Complete excision (150/151) Recurrence of lesion (7/135)
Groin	14	133	37.2	Umbilical Skin Lesion (63/70) Umbilical bleeding (38/78)	Imaging not reported (110/230)	DAGINYADI MEDIKA HEATURI (119/120) kuz Eylül Unive COO (5) ersonal use only. No other uses without permissi Progestogens (2)
Abdominal Wall <sup>a</sup>	13	13	32.5±5.7	0,0	FNA (12/230) Tissue biopsy (30/230)	GnRH (3)  Medical treatment (5/230)
Perineum	2	2	28±1.4			COC (1) Progestogens (2)
Total	88	230	38.5 (25-73)	3		GnRHa (2) Symptom improvement (3/5) Lesion decrease (1/5)
Visceral						
Liver	23	28	39.9 (25-73)	Upper abdominal pain (21/27) Abdominal mass (11/27) Consumptive syndrome (1/27) Shoulder pain (1/27) Imaging Finding (1/27)	CT (31/39) MRI (17/42) US (13/37) FNA (3/41) Tissue biopsy (5/42)	Surgery (37/43) Type of surgery Lesion resection (15) Partial hepatectomy (11) Nephrectomy (4) Partial nephrectomy (2) Distal pancreatectomy + splenectomy
Kidney	10	10	41.4 (35-53)	Local pain (6/10) Hematuria (2/10) Pyelonephritis (2/10) Incidental Finding (2/10)		(2) Cyst drainage + biopsy (2) Cholecystectomy (1) Complications Death after partial hepatectomy (1) Bile leakage after hepatic cystectomy
Pancreas	3	3	40.3 (35-43)	Epigastric pain (3/3) Acute pancreatitis (1/3)		(1) treated conservatively for 6 weeks Symptom improvement (43/43).

Biliary tract  $^{\rm b}$  2 2 40.3 (43-55) Acute liver disease (1/2) Upper abdominal pain (1/2)

Hormonal treatment (4/39)

Danazol (3) - no follow up, no surgery
GnRHa (1) – persistent symptom
proceeded to surgery

No treatment: 1 asymptomatic liver cyst

Total 38 43 40.3 (25-73)

<sup>a</sup>Rectus abdominis muscle (4 cases), Subcutanous tissue (2 cases), Transversalis muscle (1 case), Pyramidalis muscle (1 case), Pre peritoneal fat (1 case), Unspecified (3 cases). <sup>b</sup>Gallbladder (one case) and extra-hepatic bile duct (one case). FNA: fine needle aspiration; MRI: Magnetic Resonance imaging; CT: Computed Tomography; COC: combined oral contraceptive; GnRHa: Gonadotropin Releasing Hormone Agonist

Table 3 - Studies on thoracic endometriosis

Site	Studies	n	Age (median)	Symptoms	Preoperative evaluation	Treatment Options	
Thoracic endometriosis (total)	24	628	22.6 (16- 54)	Pneumothorax (70%) Right sided (80%) Pelvic endometriosis (53%)	Chest CT (16%) Chest X-ray (31%)	Downloaded for Anonymous Use For personal use only. No	r (n/a) at Dokuz Eylül Univer o other uses without permissio
Diaphragm	11*	495	35.0±3.1	Catamenial Pneumothorax (41%) Chest Pain (10%) Non- catamenial Pneumothorax (25%) Scapular pain (10%)	Diaphragm MRI (fat- suppressed T1- sequences) 33 patients: sensitivity 83%	Surgical treatment (370/495) Suture of diaphragm holes/ Partial resection (289) Stripping or coagulation of lesions (101) Adjuvant GnRHa (289)	
Pleural	5*	90	25.5 (19- 52)	Catamenial Pneumothorax (61%) Chest Pain (23%) Hemoptysis (1%)		Surgical treatment (NR) Pleural abrasion Adjuvant hormonal suppression with GnRHa or cyproterone	
Lung	21	28	34.1(19- 54)	Catamenial hemoptysis (82%) Cough (14%) Pneumothorax (14%) Dyspnea (7%)	CT in menses (89%) Bronchoscopy (67%) Chest X ray (39%)	Surgical treatment (23/28) Parenchima resection (17) Lobectomy (5) Pleural resection (1)  Hormonal treatment (4/28) GnRHa only (3)	

VATS: Thoracoscopy, MRI: Magnetic Resonance Imaging; CT: Computed Tomography, GnRHa: Gonadotropin Releasing Hormone Agonists; NR: not reported

Table 4- Studies on non-abdominal rare sites of endometriosis

Site	Studies	N	Age (median)	Symptoms	Preoperative evaluation	Treatment Options
Central Nerv	ous Syste	n				
Brain	1	1	41	Seizures, Hemiparesthesia, Headache, Dysmenorrhea	MRI hyperintense T1/ isointense T2 lesion	GnRHa + BSO with complete resolution of symptoms
Conus medullaris	4	4	30.8 (25- 40)	Paresthesia (4/4), Lumbar pain (4/4), Urinary/bowel dysfunction (4/4), Dysmenorrhea (4/4)	MRI (hyperintense T1/ isointense T2 lesion)	Surgical resection with partial (1/4)/ complete (3/4) resolution of symptoms Adjuvant hormonal treatment GnRHa (1) Danazol (3)
Lumbar vertebra	1	1	33	Lumbar pain (1/1), Dysmenorrhea (1/1)	MRI (hyperintense T1/ isointense T2 lesion)	Surgical resection + adjuvant Danazol with complete resolution of symptoms Downloaded for Ahonymous to For personal use only.
Muscles/ner	ves					
Soft tissue/ nerves <sup>a</sup>	10	10	32.6 (21- 58)	Swelling (1/1), Cyclic pain (1/1)	MRI	Surgical resection with improvement of pain symptoms in all cases. One patient (gluteal lesion) had a permanent muscular functional impairment Adjuvant hormonal treatment GnRHa (1) Combined contraceptive (1) No hormonal treatment (1) Not reported (7)
Extrapelvic sciatic nerve	2	2	36.0 (36- 39)	Gluteal pain radiating to the right dorsal tight (2/2)	MRI	Surgical excision + adjuvant GnRHa (1/2) with complete resolution GnRHa only (1/2) with complete resolution
Other sites						
Nasal	1	1	35	Cyclic epistaxis, Nasal pain, Dysmenorrhea (1/1)	Nasal endoscopy	GnRHa with complete resolution

GnRHa: Gonadotrophin releasing agonist; BSO: bilateral salpingoophorectomy; <sup>a</sup>Sites involved by endometriosis: Deltoid muscle (1), Dorsal skin (1), Gluteal (2), Obturator internus muscle and nerve (1), Piriform muscle (1), Adductor magnus muscle (1), Arm (1), Wrist (1), Gastrocnemius (1).

<sup>\*</sup>These lesions can occur simultaneously in the same patient